

Sistema Nervoso

Medula Espinal

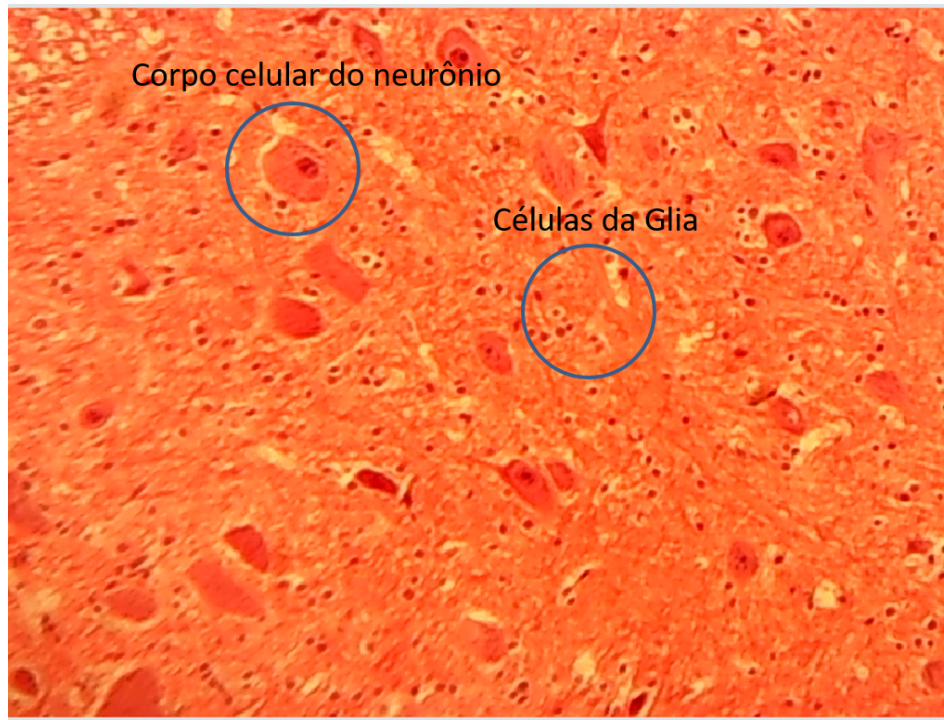

Substância Cinzenta, aumento de 400X

Canal Ependimário - ME



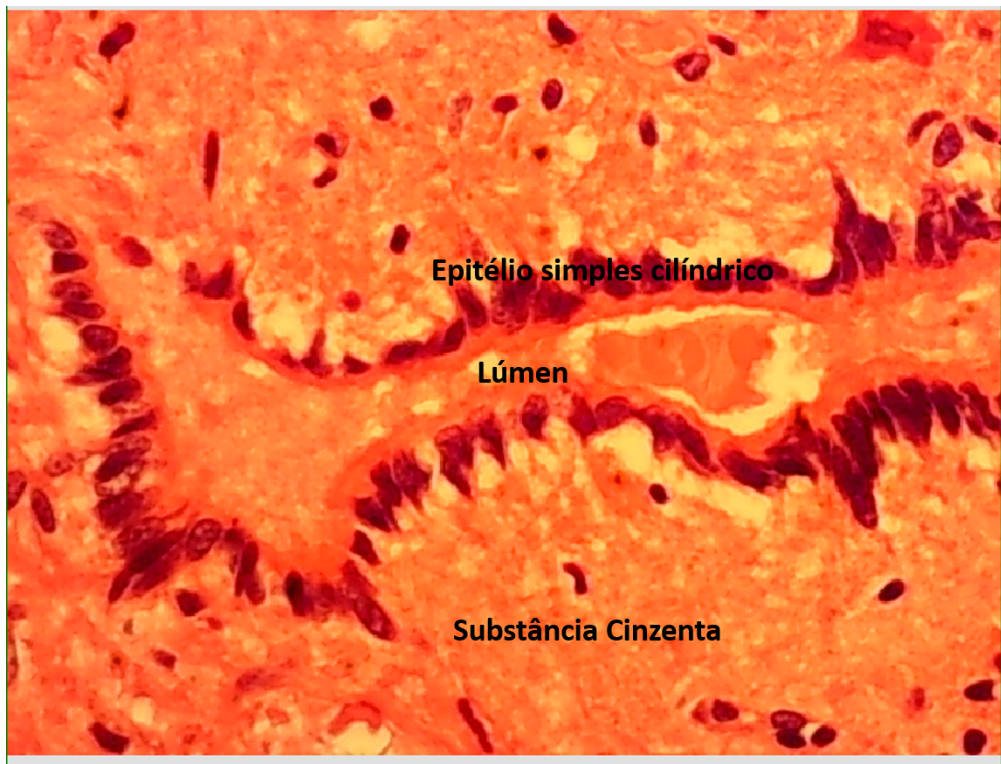

Substância Cinzenta - ME



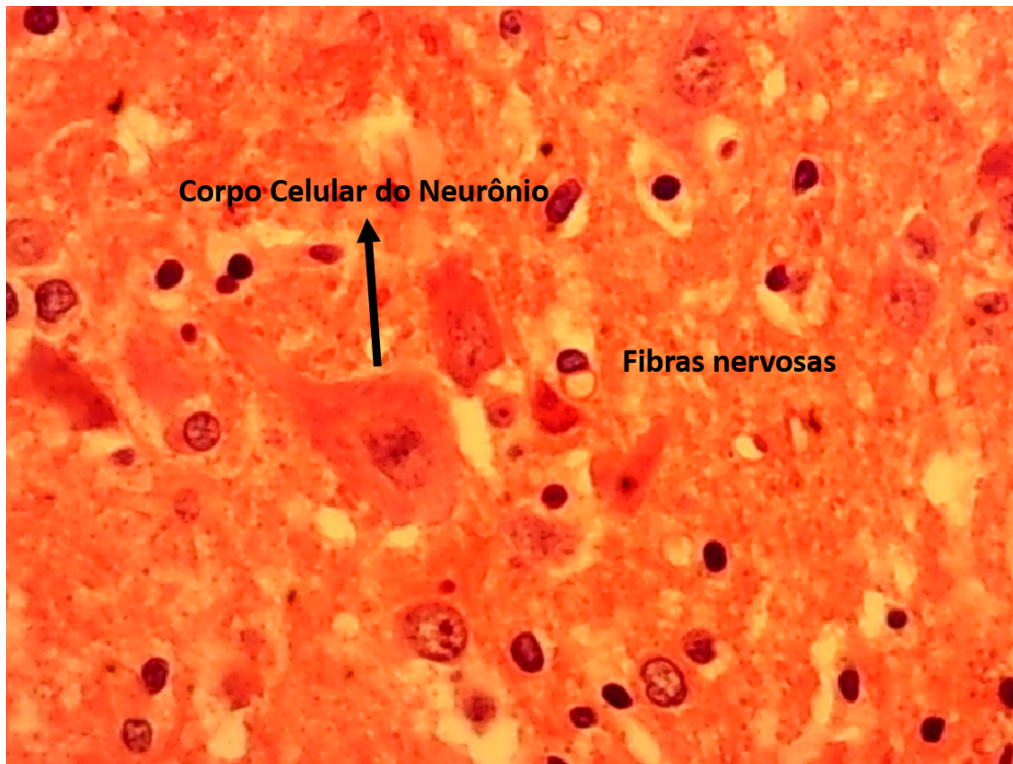

Substância Cinzenta - ME



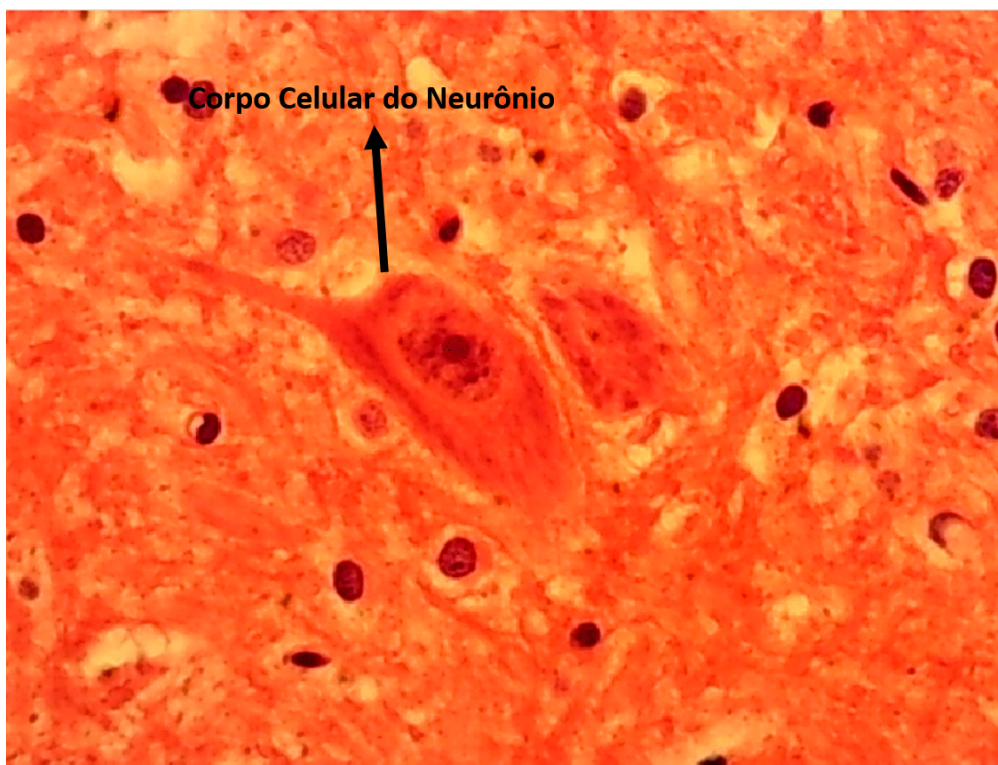

Substância Branca - ME



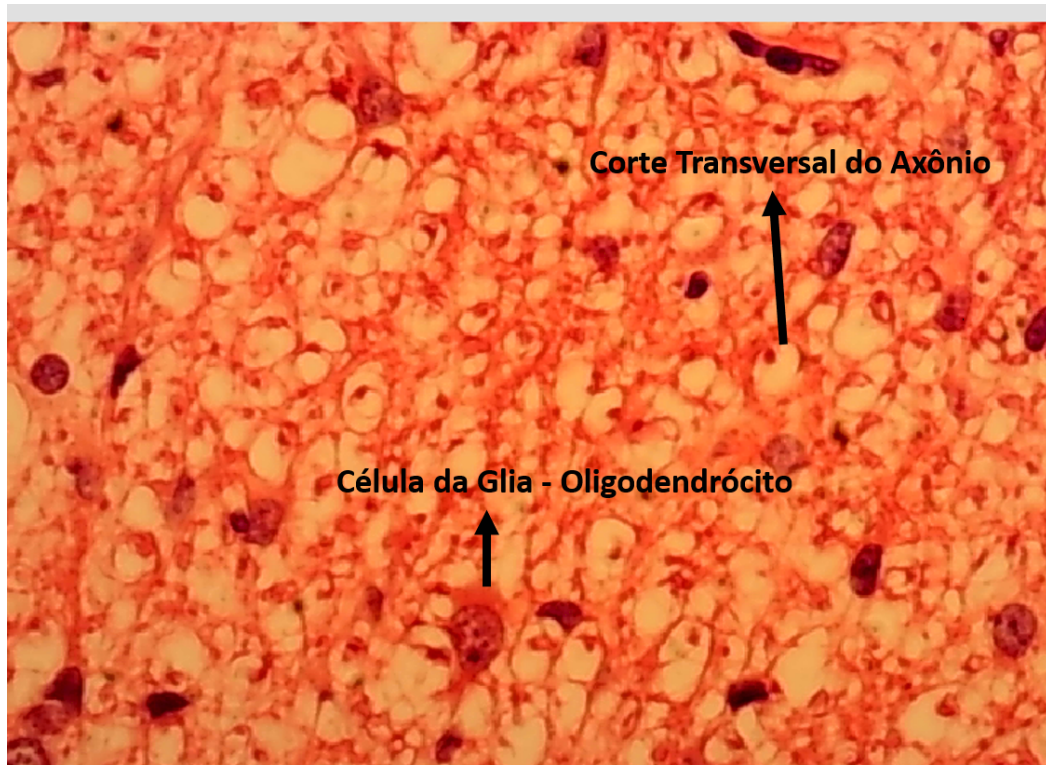

Corte da Túnica Média e Nervosa do Olho

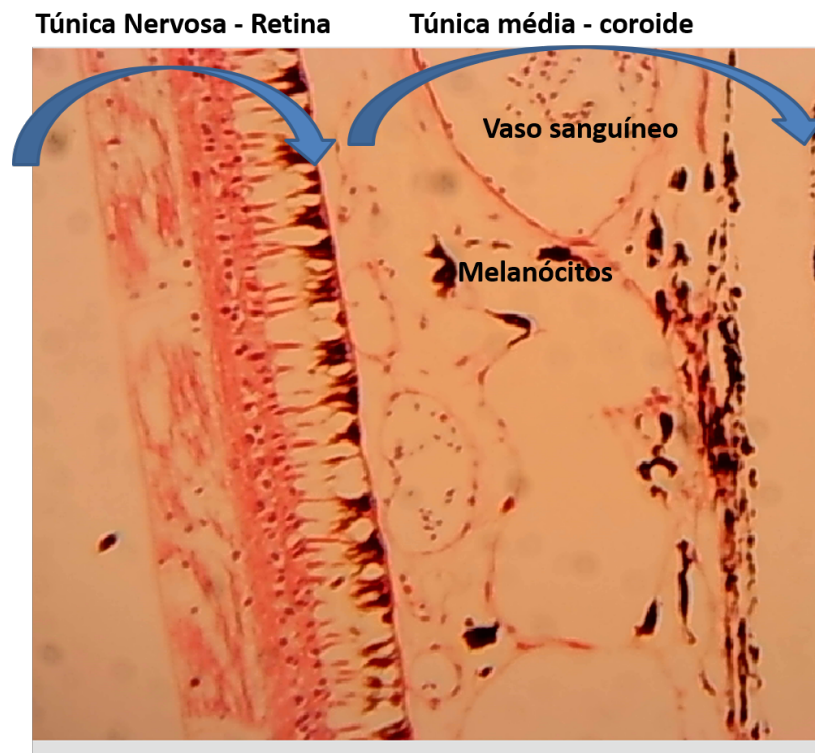

Retina – Camadas



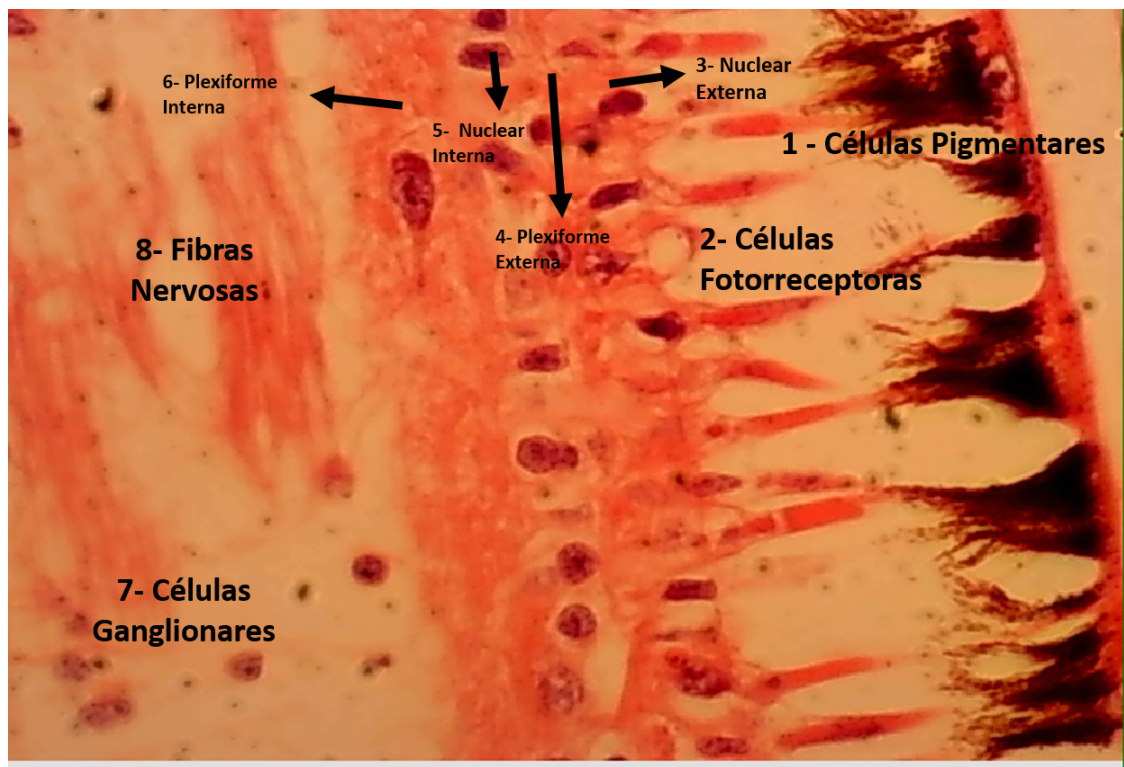

Aumento de 100X

Corte de Cerebelo



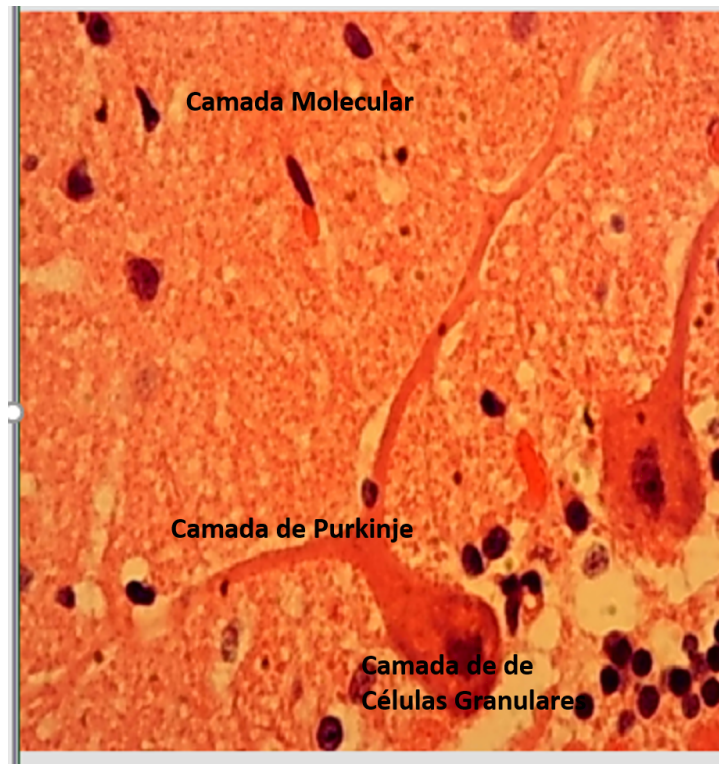

Aumento de 400X

Córtex Cerebral



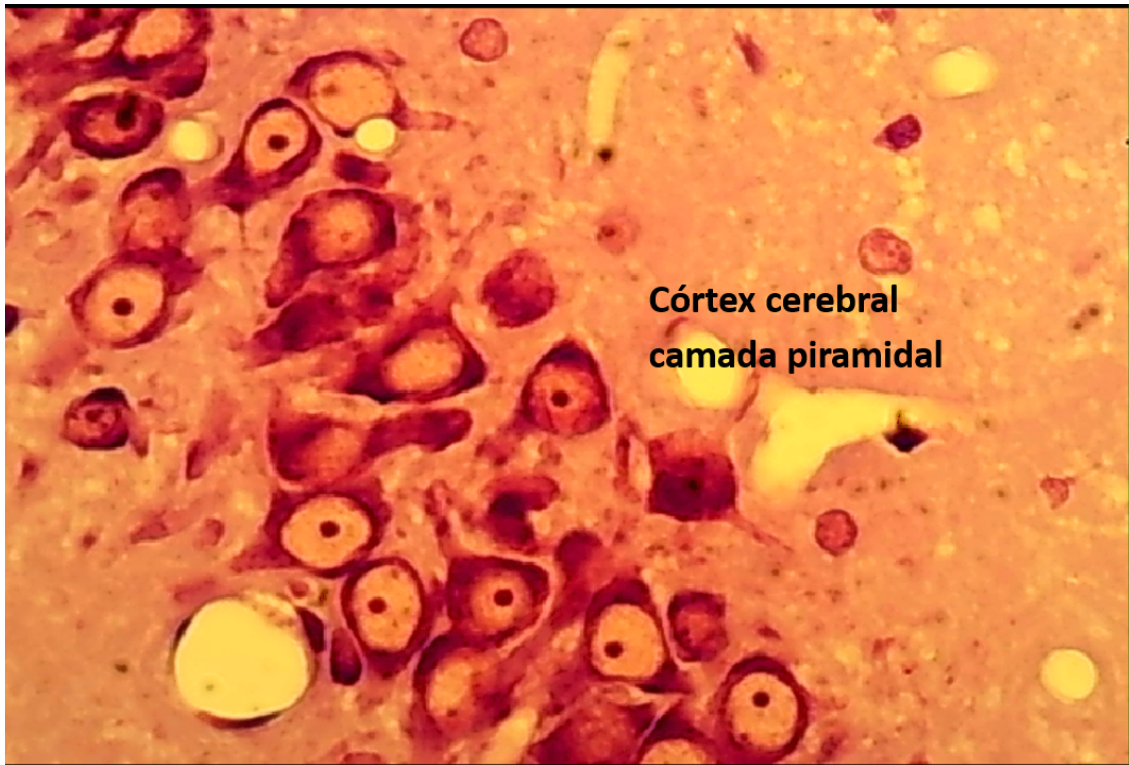

Aumento de 400X

Córtex Cerebral



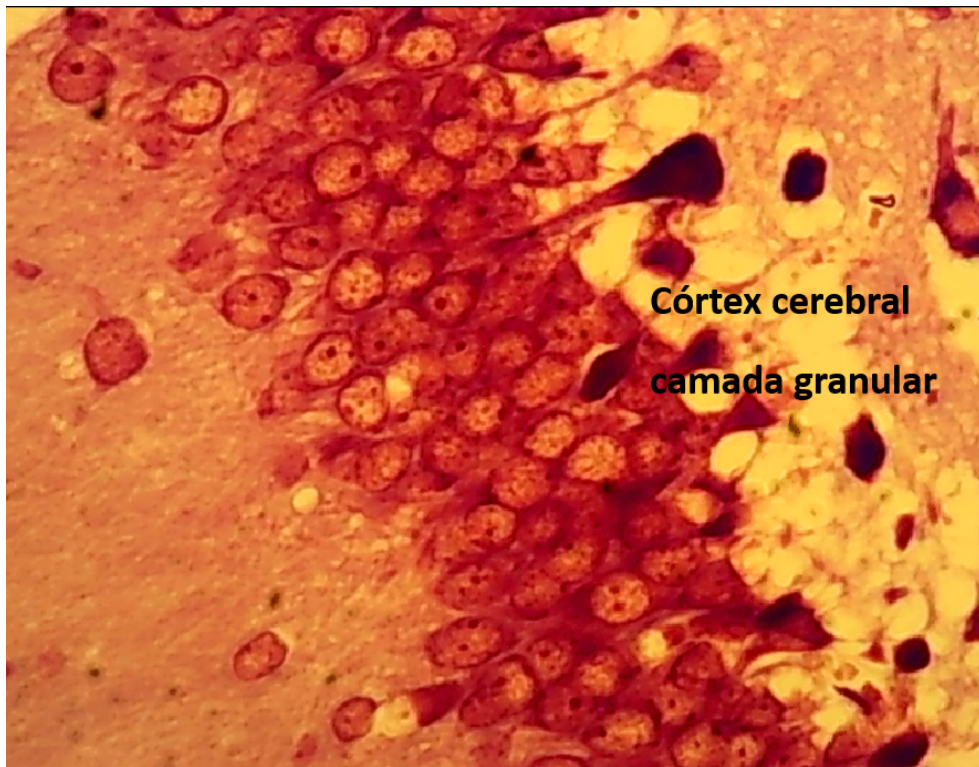

Aumento de 400X