Sistema Imunológico

TIMO



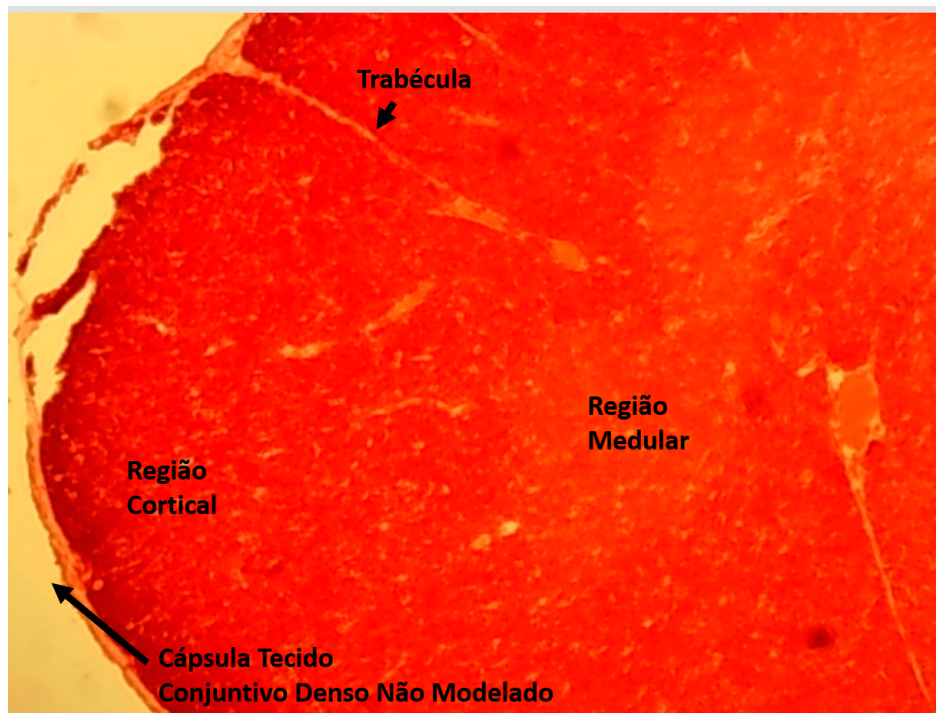

Aumento de 40X



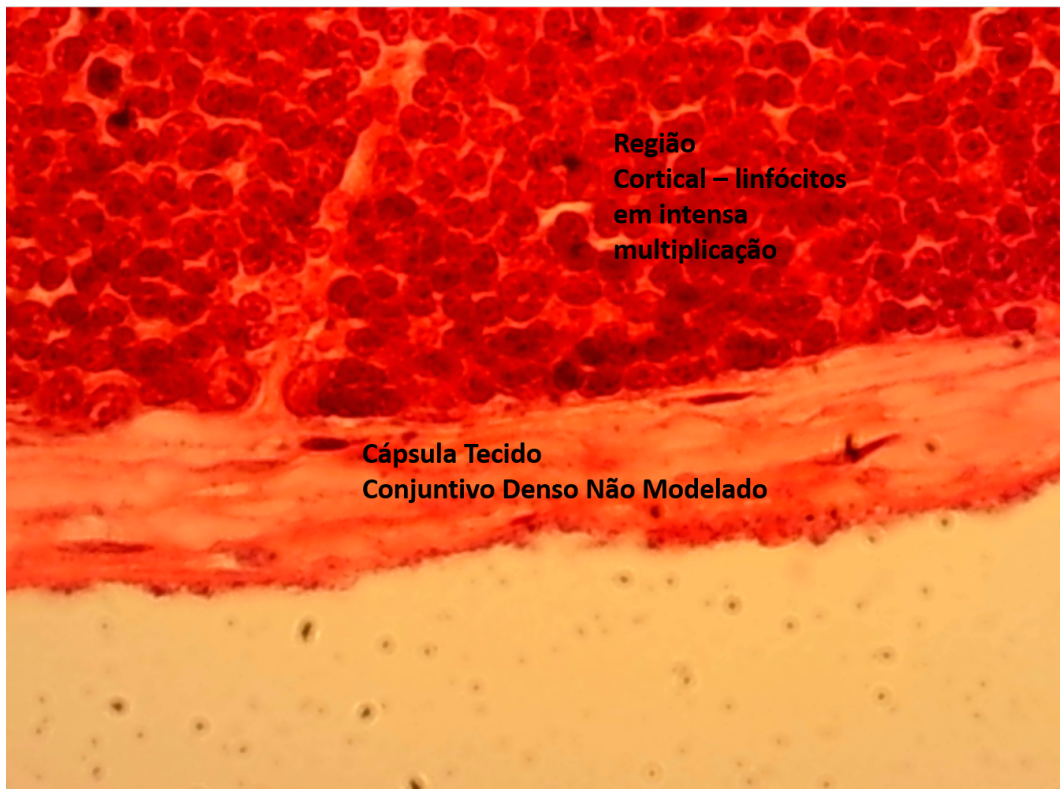

Região
Cortical – linfócitos
em intensa
multiplicação

Cápsula Tecido
Conjuntivo Denso Não Modelado

TIMO



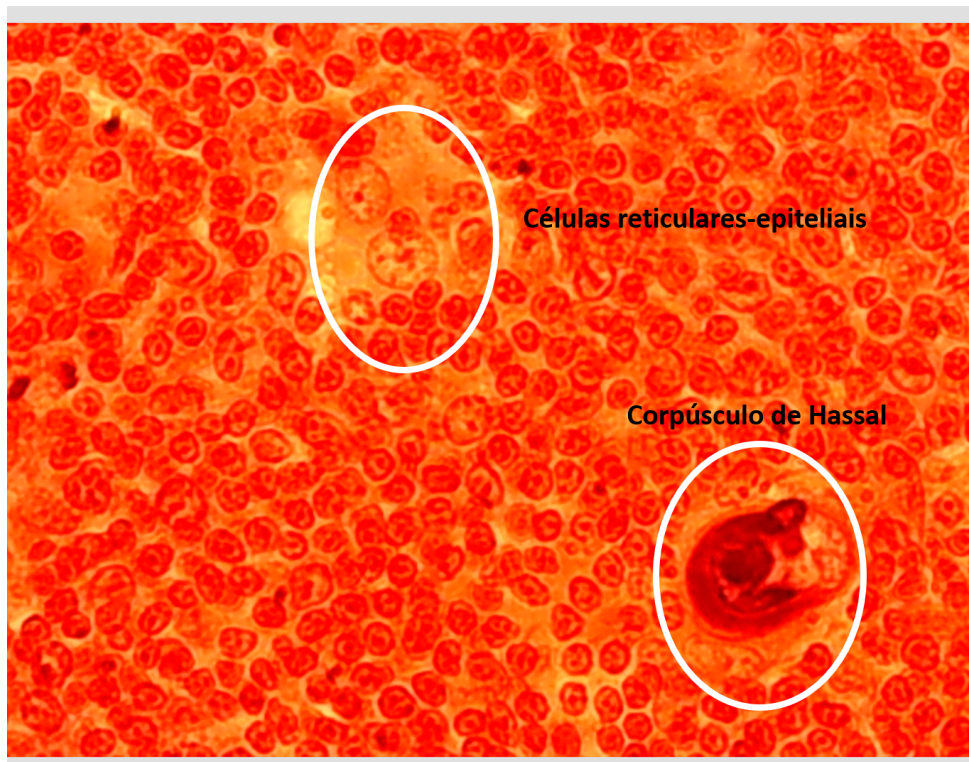

Aumento de 400X



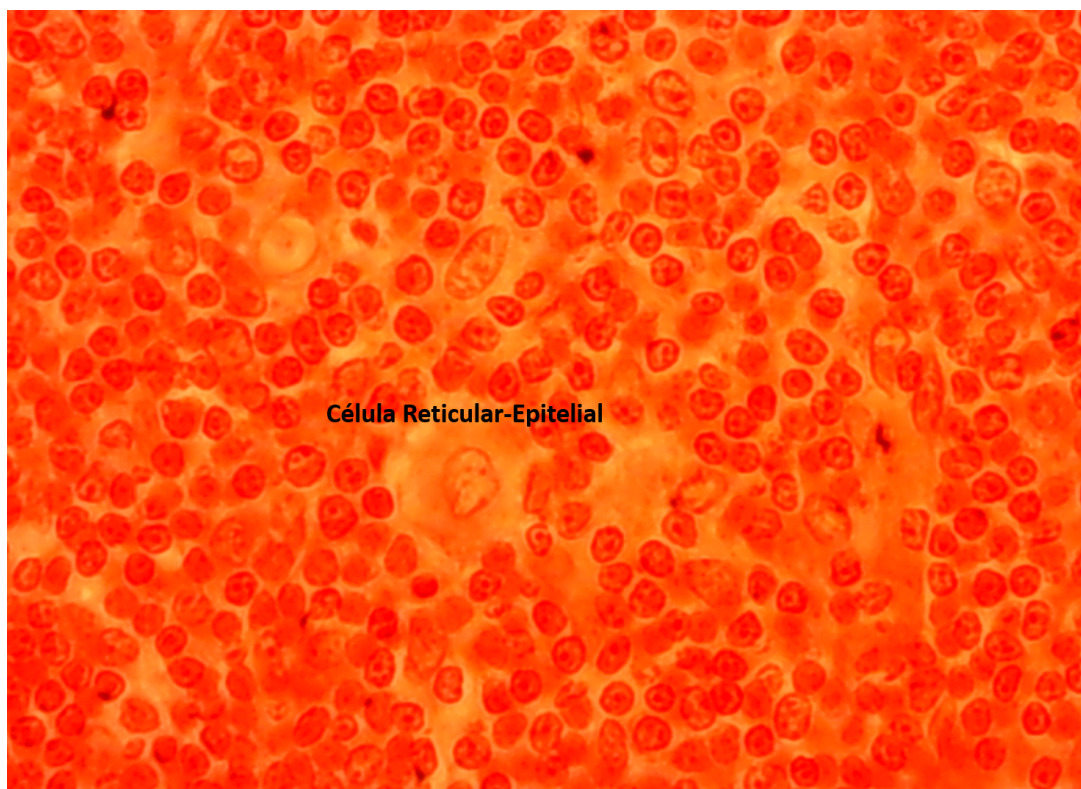

Corte Histológico do Baço



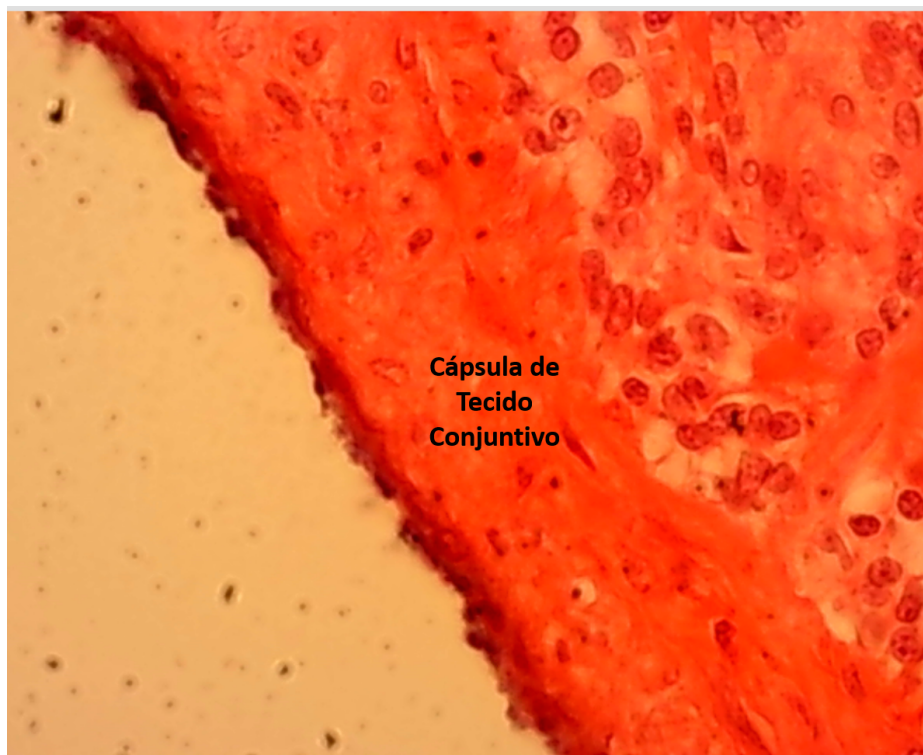

Corte Histológico do Baço



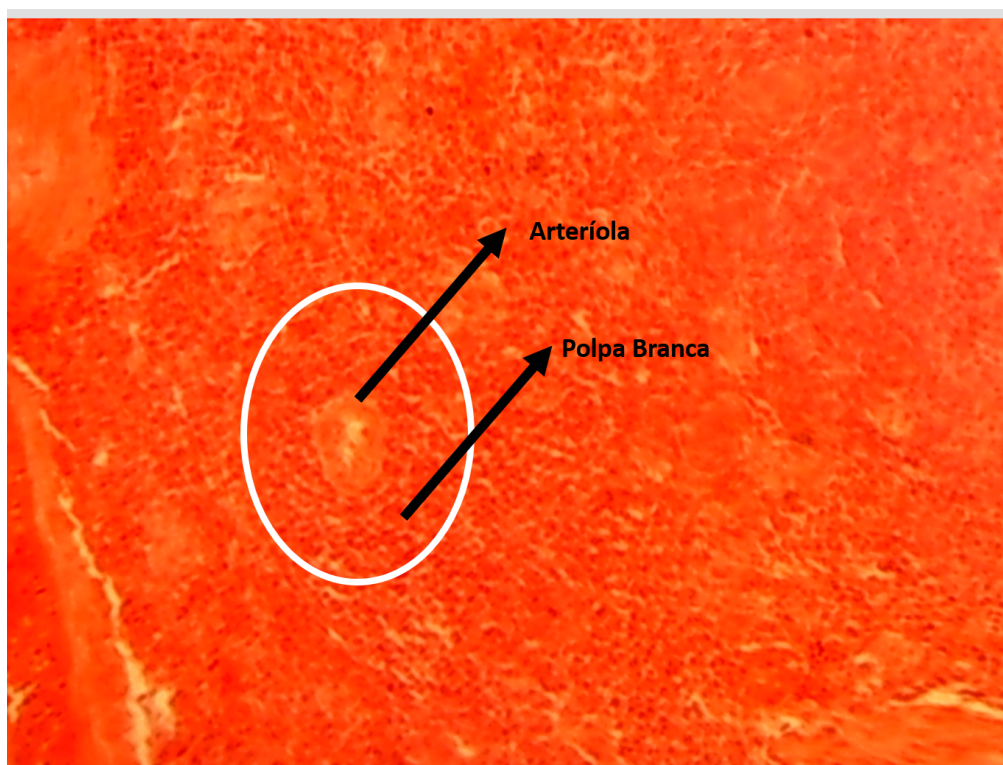

Corte Histológico do Baço



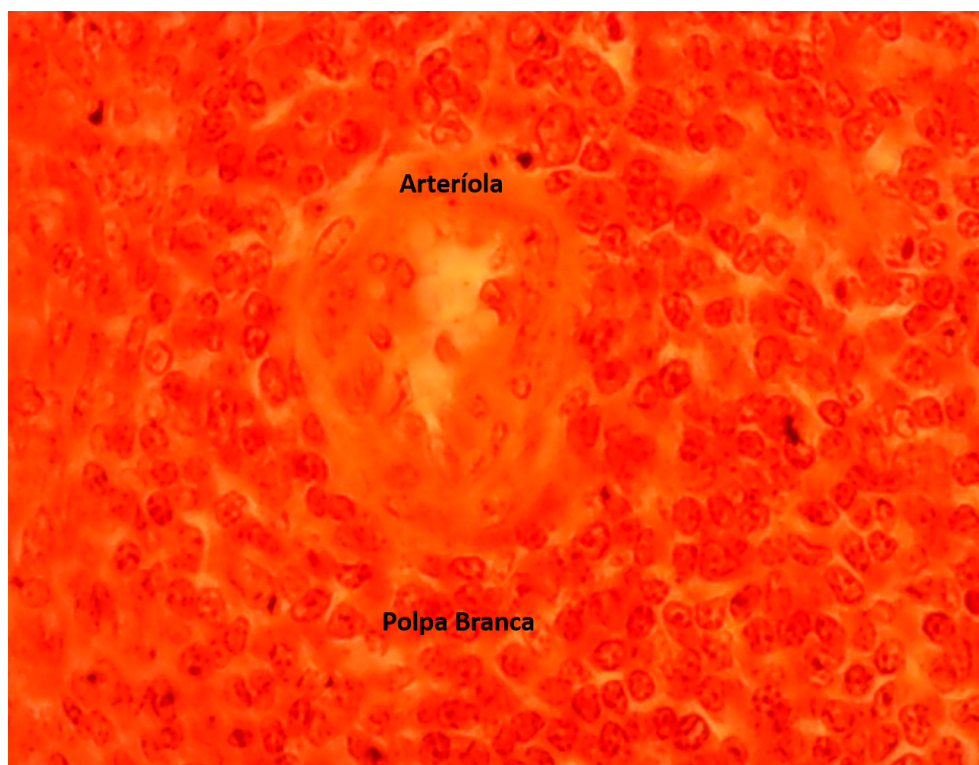

Corte Histológico do Baço



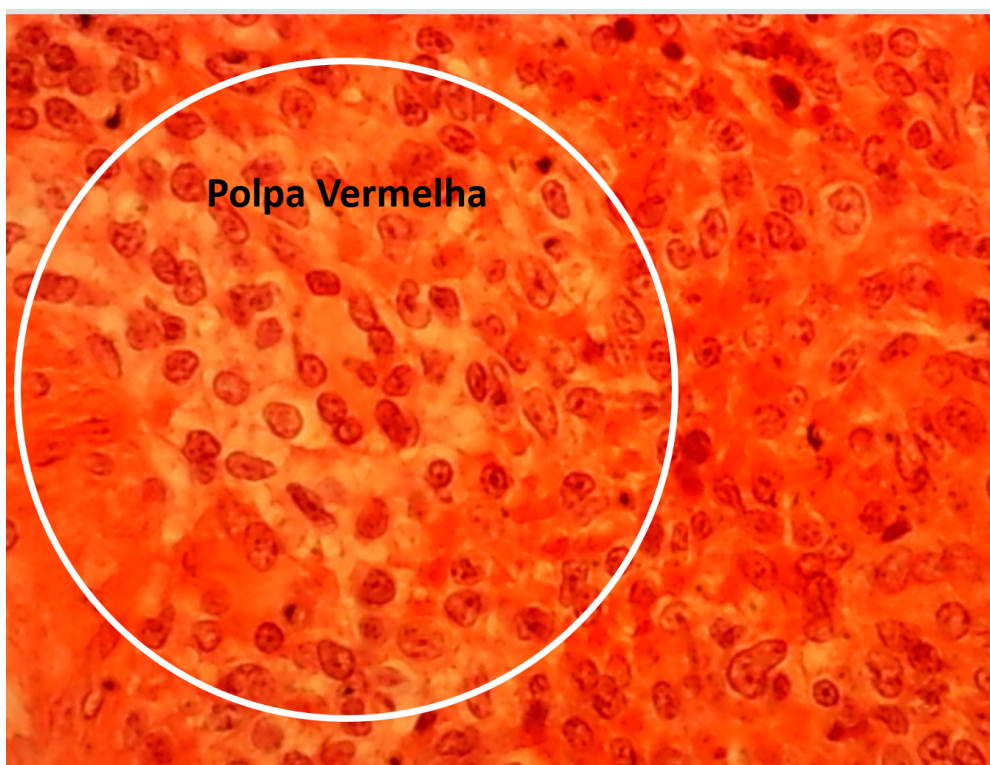

Corte Histológico Íleo

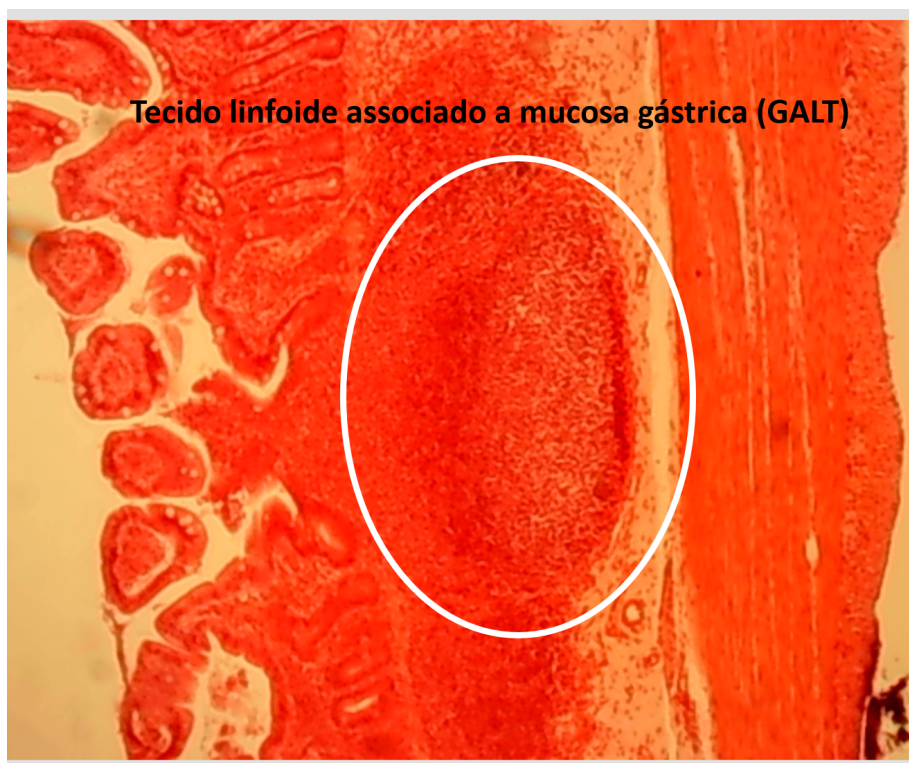

Linfonodo



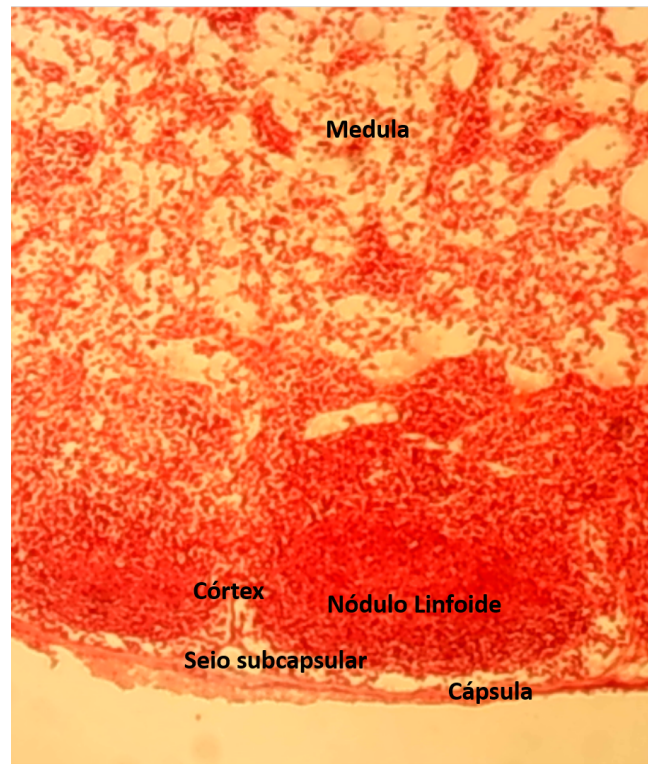

Aumento de 40X

Linfonodo



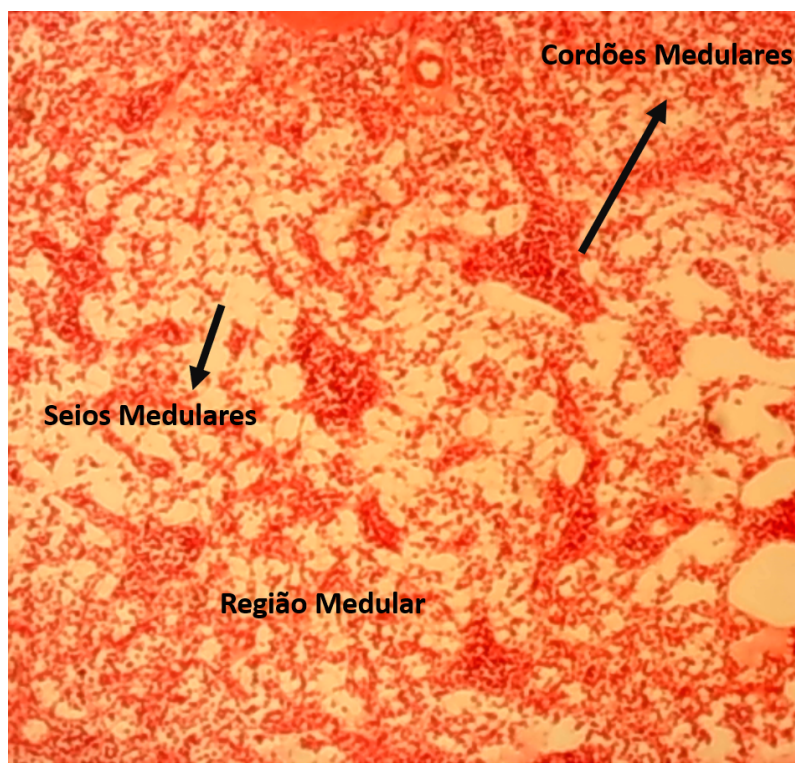

Aumento de 40X

Linfonodo



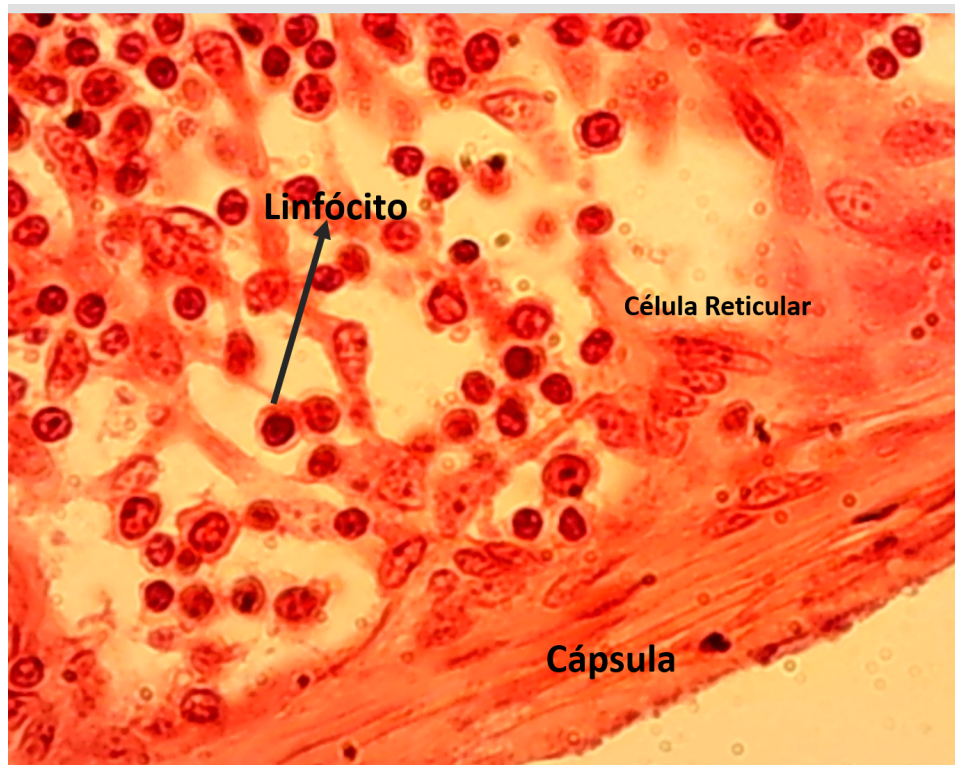

Seio Subcapsular, aumento de 400X

Linfonodo



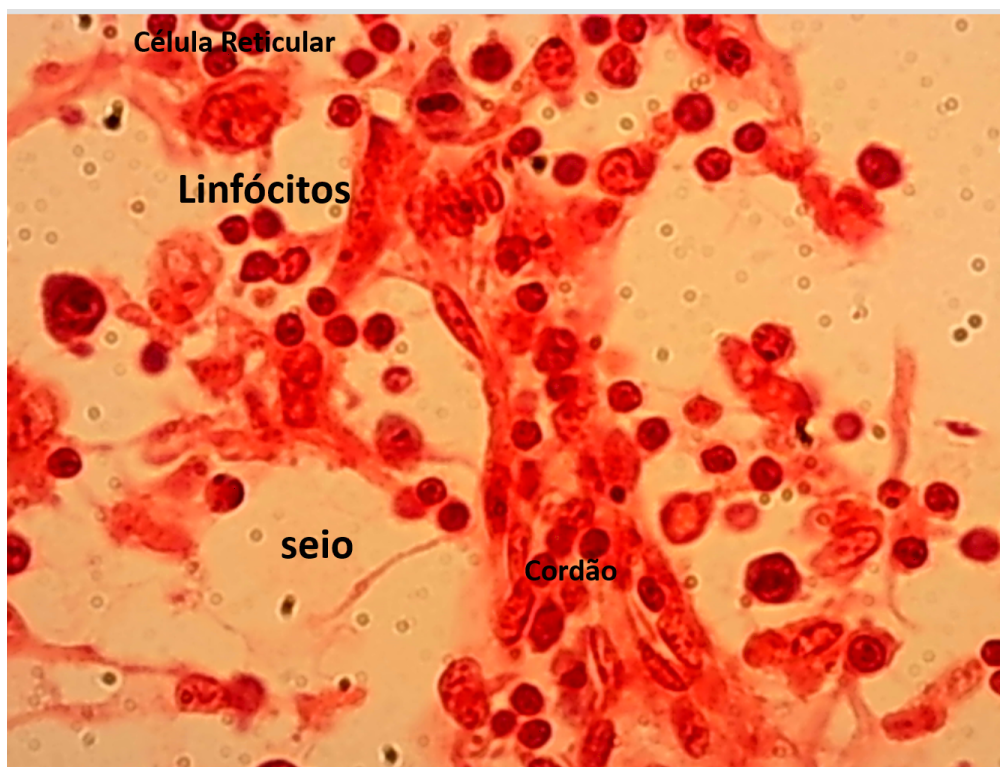

Cordões Medulares, aumento de 400X



